



## CLINICAL CASE

# Prostatic cyst: An unusual cause of hemospermia



F. Hernández-Galván\*, R. Jaime-Dávila, L.S. Gómez-Guerra, A. Gutiérrez-González, J.F. Lozano-Salinas, J.G. Arrambide-Gutiérrez

*Urology Service at the "Dr. José Eleuterio González" University Hospital and School of Medicine of the Autonomous University of Nuevo León, Mexico*

Received 27 March 2015; accepted 12 May 2015

Available online 2 July 2015

### KEYWORDS

Hemospermia;  
Intraprostatic cyst;  
Transurethral  
marsupialization

**Abstract** A 31-year-old man was referred to our service because of recurrent hemospermia over the last 4 years, there were no other symptoms like perineal pain, fever, dysuria, nocturia or urgency; this patient only presented hemospermia with clots. Genital examination was normal. Semen analysis showed no change in volume and pH; however, hemospermia and asthenozoospermia were observed. The semen culture was normal. Ultrasonography only revealed the presence of a cystic lesion adjoining the prostate gland, next to the bladder neck. The retrograde urethrogram was normal. The CT scan revealed only a small calcification in the right seminal vesicle. Endoscopic cystourethroscopy demonstrated 2 cystic dilatations arising on both sides of the prostate gland adjacent to the bladder neck, behind the verumontanum with vessels running over the surface prostatic cyst dilatation. The diagnosis of prostatic gland cystic dilatation was reached and confirmed by pathology that reported fibroconnective tissue with fibrosis and hyalinization. Transurethral unroofing of the cyst was performed separately with a successful outcome.

© 2015 Universidad Autónoma de Nuevo León. Published by Masson Doyma México S.A. This is an open access article under the CC BY-NC-ND license (<http://creativecommons.org/licenses/by-nc-nd/4.0/>).

## Introduction

Prostatic cysts, although an infrequent diagnosis in men, are usually asymptomatic and mostly detected incidentally during abdominal or transrectal ultrasonography. Etiological factors include chronic prostatitis as a cause of lateral

prostatic cysts and congenital disease as a cause of mid-line cysts. Existing scientific publications on prostatic cysts are mostly isolated case reports, which highlights their uncommon occurrence and even lower propensity for causing symptoms.<sup>1</sup> We report a case of a benign prostatic cyst with hemospermia.

## Case report

A young 31-year-old male was presented to us with hemospermia with a duration of more than 4 years. Consecutive hemospermia was present in each ejaculation with abundant

\* Corresponding author at: Servicio de Urología del Hospital Universitario "Dr. José Eleuterio González" de la Universidad Autónoma de Nuevo León, Av. Francisco I. Madero s/n, Col. Mitras Centro, Monterrey, NL CP 64460, Mexico. Tel.: +52 81 83331713.

E-mail address: [ferher98@yahoo.com](mailto:ferher98@yahoo.com) (F. Hernández-Galván).



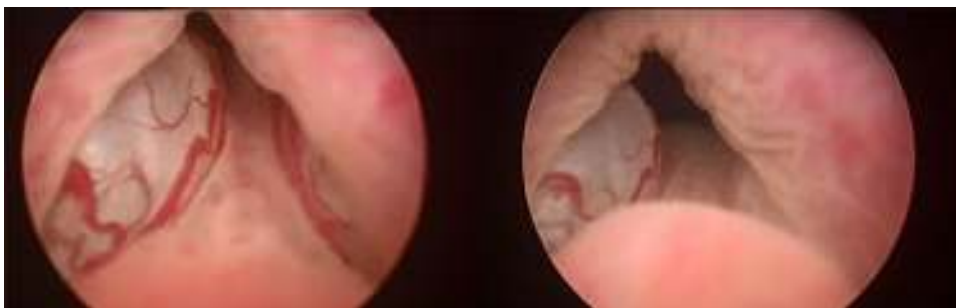

**Figure 1** Cystoscopy image. Blood vessels are visible.

blood clots. There were no others symptoms like perineal pain, fever, dysuria, nocturia or urgency. No urinary tract infection or prostatic infection was reported.

Initial evaluation included a urine microscopic analysis, semen culture, and a screening abdominal ultrasonography, which documented the presence of a prostatic cyst. A CT scan was performed to evaluate the seminal vesicles and a small calcification was found in the right seminal vesicle (not shown). His sperm count was  $36 \times 10^6$  sperm per milliliter (normal  $15 \times 10^6$ ) with  $10^9 \times 10^6$  sperm in the total count (normal  $39 \times 10^6$ ), the progressive motility was 55% (normal 32%), white blood cells was  $1 \times 10^6$  (normal  $1 \times 10^6$ ) and red blood cells were abundant (normal  $0 \times 10^6$ ). After the surgery, the semen analysis parameters were sperm count  $33 \times 10^6$  sperm per milliliter, with  $99 \times 10^6$  sperm in the total count, the progressive motility was 54%, white blood cells was  $1 \times 10^6$ , and red blood cells  $0 \times 10^6$ . The patient was initially managed with antibiotic therapy. A retrograde urethrogram did not reveal any communication with the prostatic cyst.

The patient underwent cystoscopy and transurethral resection of the prostatic cyst (Fig. 1). Back pressure

changes were noted in this case. The roof of the cyst was resected with minimal coagulation under direct vision with a wire loop to marsupialize the cyst. Care was taken to spare the bladder neck and verumontanum to prevent retrograde ejaculation (Fig. 2). The resection resulted in drainage of a clear fluid. Cold-cup biopsies taken from the cyst wall revealed non-urothelial epithelium with no preneoplastic changes. A 16 F Foley catheter was placed overnight and the patient was discharged the next morning. Follow-up at one, three and six months demonstrated unobstructed urinary flow and normal ejaculation.

## Discussion

Prostatic cysts include the utricle cyst, the Müllerian duct cyst, the hemorrhagic prostatic cyst, the hydatid cyst, and cysts associated with prostatitis. Our patient had a lateral cyst near the bladder neck in the right side and another small cyst in the left side. He was concerned about his hemospermia, because there was more than before in each event and this was the reason he came to the hospital. The patient



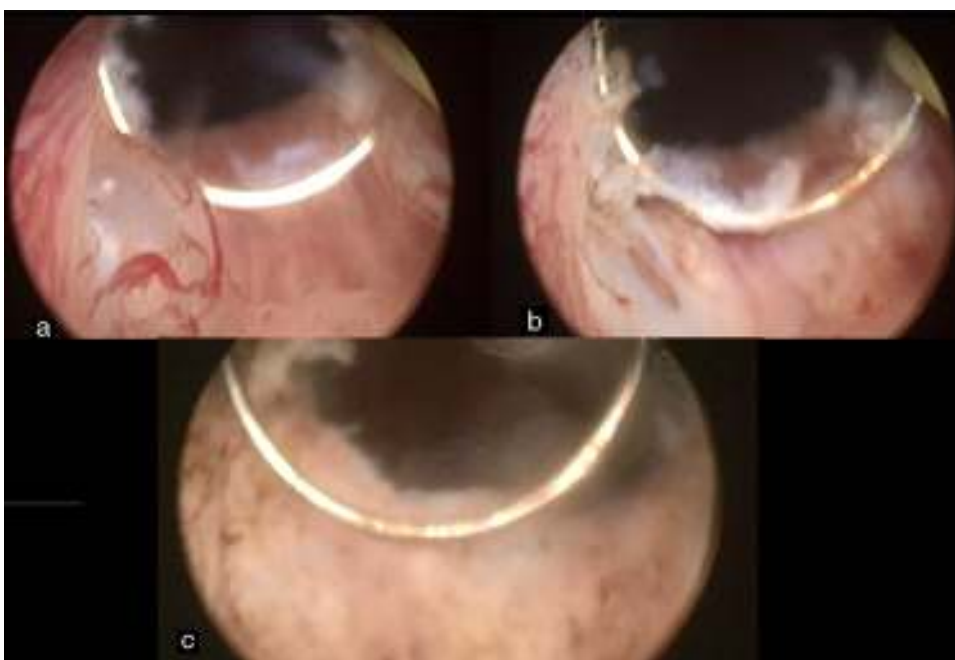

**Figure 2** Transurethral resection: (a) before; (b) during; (c) post-resection.

never referred to pelvic pain, dysuria or perineal pain; his only symptom was hemospermia. He had no infertility problem (he had 2 children, aged 6 and 4). After the surgery and to date, he has never presented hemospermia again, and his sperm count parameters are normal. Some cysts are primarily prostatic glandular in origin and are acquired later in life. Most lateral prostatic cysts are related to chronic prostatitis.<sup>2,3</sup> Symptomatic prostatic cysts are a cause of chronic pelvic pain, upper or lower urinary tract infection (UTI), infertility, hemospermia and, rarely, malignancy.<sup>4-6</sup> In our case the only symptom was hemospermia, no infertility and no pelvic or perineal pain were present.

Some therapeutic options for managing prostatic cysts include transrectal aspiration with or without sclerotherapy, transurethral marsupialization, and open surgery. Some authors report durable recurrence-free results in a series of patients with medial prostatic cysts treated with transurethral incision.<sup>4,7</sup> We treated this patient by means of a transurethral marsupialization and fulguration of the vessels. This led to full recuperation, and the patient was discharged the next day without pain and he had an uneventful recovery.

Valuable information was obtained by performing a cystourethroscopy, demonstrating that the vessels ran over the cyst, which is by itself an unusual finding. This was important because hemospermia is usually treated only with antibiotics. In our case, the solution was marsupialization of the cyst and fulguration of the dilated vessels.

## Conflicts of interest

The authors have no conflicts of interest to declare.

## Funding

No financial support was provided.

## References

1. Saha B, Sinha RK, Mukherjee S, et al. Midline prostatic cyst in a young man with lower urinary tract symptoms. *BMJ Case Rep.* 2014, <http://dx.doi.org/10.1136/bcr-2014-207816>.
2. Issa MM, Kalish J, Petros JA. Clinical features and management of anterior intraurethral prostatic cyst. *Urology.* 1999;54:923.
3. Tamaki M, Isogawa Y, Ohmori K. A case of prostatic cyst. *Hinyokika Kyo.* 1994;40:537-40.
4. Dik P, Lock TM, Schrier BP, et al. Transurethral marsupialization of a medial prostatic cyst in patients with prostatitis-like symptoms. *J Urol.* 1996;155:1301-4.
5. Xing JP, Dang JG, Wu D, et al. Papillary cystadenoma in a Mullerian duct cyst: report of a case with review of literature. *Zhonghua Nan Ke Xue.* 2006;12:218-21.
6. Etherington RJ, Clements R, Griffiths GJ, et al. Transrectal ultrasound in the investigation of hemospermia. *Clin Radiol.* 1990;41:175-7.
7. Jarow JP. Diagnosis and management of ejaculatory duct obstruction. *Tech Urol.* 1996;2:79-85.